## Case Report



# **Acute Pancreatitis After Acute Aortic Dissection: Report of a Case** and Review of the Literature

Ahmet BAYDIN<sup>1a</sup>, Selim GENC<sup>2</sup>, Dursun AYGUN<sup>3</sup>, Arif Onur EDEN<sup>2</sup>, Turker YARDAN<sup>1</sup>, Muzaffer BAHCİVAN<sup>4</sup>

<sup>1</sup>Ondokuz Mayis University, Faculty of Medicine, Department of Emergency Medicine,

#### ABSTRACT

Acute aortic dissection (AAD) is an uncommon clinical picture with a high mortality rate. Early diagnosis and treatment are important in decreasing the mortality. Clasically, AAD is characterized by a severe sudden onset pain of the chest, back, and abdomen. However, the patients with AAD may admit with a variety of different clinical findings as due to level of dissection in the aorta. In this study, our aim is to emphasize that the ADD rarely will cause gastrointestinal symptoms. In this paper, we reported a case of ADD caused acute pancreatitis, presenting in emergency department with abdominal pain. ©2008, Ondokuz Mayis University, Medical Faculty.

Key words: Acute pancreatitis, aortic dissection, gastrointestinal complication

#### ÖZET

#### Akut aort diseksiyonu sonrasında gelisen akut pankreatitli bir olgunun sunumu ve literatürün gözden gecirilmesi

Akut aort diseksiyonu (AAD) nadir görülen ve mortalitesi yüksek bir klinik tablodur. Erken teşhis ve tedavi mortalitenin azaltılmasında önemlidir. Klasik olarak AAD ani ve şiddetli göğüs ağrısı, sırt ağrısı veya karın ağrısı ile karakterizedir. Ancak AAD'lu hastalar diseksiyonun bulunduğu bölgeye bağlı olarak çok farklı klinik bulgularla başvurabilirler. Bu çalışmadaki amacımız AAD'nun nadiren de olsa gastrointestinal semptomlara neden olabileceğini vurgulamaktır. Bu yazıda karın ağrısı şikayeti ile acil servise başvuran ve akut pankreatite neden olan AAD'lu bir olgu sunulmuştur. ©2008, Ondokuz Mayıs Üniversitesi, Tıp Fakültesi

Anahtar kelimeler: Akut pankreatit, aort diseksiyonu, gastrointestinal komplikasyon

Acute aortic dissection (AAD) is relatively rare and is often fatal disease caused by a tear in the aortic intimae (1). The presenting symptoms and signs of aortic dissection are so myriad and nonspecific that dissection may be overlooked initially in up to 40% of cases (2). Thus the patients with AAD may present to emergency department with very different complications in relation with affected area. It is clear that the frequency of AAD induced complications is according to localizations involved of the aorta. However, the number of patients presenting with AAD induced pancreatitis is uncommon in the literature.

Major gastrointestinal complications such as gastrointestinal hemorrhage, dysphagia, acute abdomen, bowel obstruction, and ischemic colitis have been referred to occur after aortic dissection in the published English literature (3-5). This case report describes a patient with AAD induced pancreatitis, who was initially presented with abdominal pain.

### CASE REPORT

A 52-year-old male was admitted to our emergency service with complaints of suddenly started severe epigastric pain and

The patient said that the pain was very severe and had spreaded towards his chest and left arm.

He had a history of hypertension diagnosed 4 years ago and regulated by antihypertensive drugs. On physical examination, the abdomen was tender in all areas. Blood pressure was 110/70 mmHg; pulse rate, 60/minute; and respiration rate, 20/minute. The main laboratory findings were: WBC count, 11900/uL (3580–11070); serum amylase, 2290 U/L (28–100); serum lipase, 2777 U/L (13–60); total bilirubin, 1,9 mg/dL (0,1–1,5); serum AST 309 U/L (8–46 U/L), and serum ALT 171 U/L (7–46) while other findings were within normal limits. In radiological examination, widening in mediastinum was seen on chest X-ray (Figure 1).

<sup>&</sup>lt;sup>2</sup> Ondokuz Mayis University, Faculty of Medicine, Department of Emergency Medicine,

<sup>&</sup>lt;sup>3</sup> Ondokuz Mayis University, Faculty of Medicine, Department of Emergency Medicine,

Ondokuz Mayis University, Faculty of Medicine, Department of Kardiovascular Surgery, Samsun-TURKEY

<sup>&</sup>lt;sup>a</sup> Corresponding Adress: Dr. Ahmet Baydın, Ondokuz Mayis University, Faculty of Medicine, Emergency Medicine, 55139-Samsun - TURKEY

<sup>&</sup>lt;sup>b</sup>Presented at the 4<sup>th</sup> European Congress on Emergency Medicine 4–8 October, Heraklion-Crete, Greece 2006 Tel: +90 362.312 19 19/ extention 2096 Fax: (90).362. 457 60 41 e-mail: abaydin@omu.edu.tr

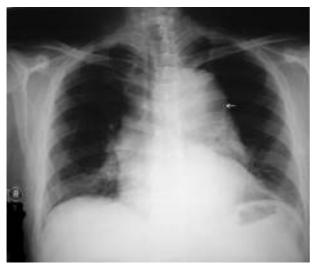

**Figure 1.** The chest roentgenogram of the patient shows the widening in mediastinum. In addition with the widening of descending aorta was seen.

Thoracic and abdominal computed tomography that was performed to rule out AD showed an intimal flap which was separated the aortic lumen into two parts which were extended from the proximal descending aorta to the truncus celiac and the superior mesenteric arteries (Figure 2A, 2B).

There were a increasing in the size of the pancreas, heterogeneity in the parenchyma of the pancreas, and increased density in peripancreatic tissue with fat.After clinical and radiological evaluation, type III aortic dissection and acute pancreatitis were diagnosed and medical treatment was administered in the Emergency Department. Then the patient was transferred to the cardiovascular surgery department for further medical treatment.

The laboratory abnormalities returned to normal levels 7 days after admission (Table 1). The patient was clinically stabile as long as his hospitalization period. The patient was discharged from the hospital according to the consideration and suggestion of cardiovascular surgeons.

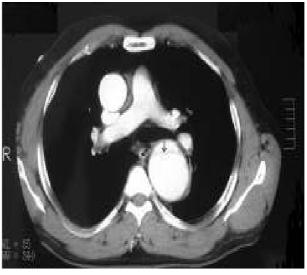

**Figure 2a.** This axial CT scan at the level of main pulmoner artery shows normal appearance of ascending aorta but in the other hand the widening of descending aorta with divided aortic lumen by an intimal flap.

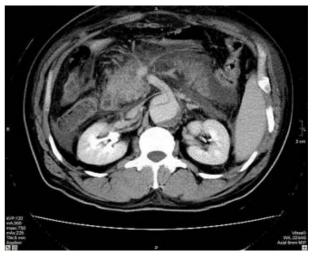

**Figure 2b.** This axial CT scan at the level of the mesenteric artery shows intimal flep dividing the aortic lumen and reaching to the superior mesenteric artery. In the same time CT scan shows left and right anterior pararenal fluid density, and around the pancreatic tail due to pancreatitis.

 Table 1. Laboratory Values.

Variable	First Hospital Day	Seventh Hospital Day
Hemetocrit (%)	40.2	32.7
Hemoglobin (g/dL)	13.9	10.8
White cells (thousand/uL)	11.9	13.3
Differential count (%)		
Neutrophils	84.9	78
Lymphocytes	9.7	11.6
Platelets (thousand//uL)	145	180
Mean corpuscular volume (fL)	89.1	90.9
Prothrombin time (10-14 sec)	12.5	11.5
Partial-thromboplastin time (25-35 sec)	20.4	20.2
Sodium (mEq/L)	133	145
Potassium (mEq/L)	5.4	4.2
Chloride (mEq/L)	96	109
Serum amylase (28–100 U/L)	2290	60
Serum lipase (13–60 U/L)	2777	62
Total bilirubin (0.1–1.5 mg/dL)	1.9	1.5
Serum AST (8–46 U/L)	309	48.1
Serum ALT (7–46 U/L)	171	35.6

#### DISCUSSION

AAD is an important disease, although it is rare, which may lead to several complications according to localizations involved. Complications often occur randomly, and the outcome is often fatal (5). Some complications such as myocardial infarction, stroke and hemiparesis were reported previously in the literature (6-8). To our knowledge, acute pancreatitis as a form of presentation of AAD is unusual. Pombo et al and Goff et al reported a case of pancreatitis following AAD (9, 10). Our case is the third report, in which AP is secondary to acute AAD.

Generally, acute pancreatitis (AP) may occur in the postoperative period of various surgical procedures such as abdominal aortic aneurysm repair, and cardiac surgery (11, 12). In these cases, systemic and regional hypoperfusion, atheromatous emboli to arteries supplying the pancreas, and direct trauma to the pancreas during the operation from surgical dissection have been distinguished in the causes of acute pancreatitis. Similarly, AAD induced acute pancreatitis may be associated with ischemia. We believe that in our patient, an ischemia secondary to hypoperfusion may be responsible for the AP.

#### REFERENCES

- Nienaber CA, Eagle KA. Aortic dissection: new frontiers in diagnosis and management, Part I: from etiology to diagnostic strategies. Circulation 2003; 108: 628–635.
- Olin JW, Fuster V. Acute aortic dissection: the need for rapid, accurate, and readily available diagnostic strategies. Arterioscler Thromb Vasc Biol 2003; 23: 1721–1723.
- O'Dell KB, Hakim SN. Dissecting thoracic aortic aneurysm in a 22-year-old man. Ann Emerg Med 1990; 19: 316–318.
- Elloway RS, Mezwa DG, Alexander T. Foregut ischemia and odynophagia in a patient with a type III aortic dissection. Am J Gastroenterol 1992; 87: 790–793.
- Khan IA, Nair CK. Clinical, Diagnostic, and Management Perspectives of Aortic Dissection. Chest 2002; 122: 311-328.
- Kawano H, Tomichi Y, Fukae S, et al. Aortic Dissection Associated with Acute Myocardial Infarction and Stroke Found at Autopsy. Internel Medicine 2006; 45: 957–962.
- Morita S, Shibata M, Nakagawa Y, Yamamoto I, Inokuchi S. Painless Acute Aortic Dissection With a Left Hemiparesis. Neurocritical Care 2006; 4: 234–236.

Elevated serum amylase and/or lipase, particularly when their serum levels are more than three times of normal, are diagnostic for acute pancreatitis (13).

The increased serum levels of these enzymes may be related to an ischemic pancreatic disease. Thus, in the absence of any pancreatic disease, increased enzyme levels may point to aortic dissection.

As mentioned above, the probable pathological mechanism is ischemia of pancreas as a result of obstruction of arterials supplying the pancreas. When there is ischemia in the pancreas, amylase and lipase enter the bloodstream directly or via the lymphatic. In result, serum amylase and lipase levels rise and contribute to the biochemical diagnosis of acute pancreatitis (14).

In summary, acute pancreatitis following acute aortic dissections is uncommon, but its true incidence may be higher than those reported here. The diagnosis of aortic dissection should be considered in a patient presenting with unexplained gastrointestinal symptoms, especially those associated with acute pancreatitis.

- Baydin A, Nargis C, Nural MS, et al. Painless, Acute Aortic Dissection Presenting as an Acute Stroke. MT Sinai J Med 2006; 73: 1129–1131.
- Pombo F, Marini M, Beraza A, Rodriquez E. Aortic Dissection Presenting as Acute Pancreatitis: CT Diagnosis. Comput Med Imaging Graph 1991; 15: 407-409.
- Goff WB, Lawrence DP, Burkhard TK. Aortic dissection in acute pancreatitis. J Am Osteopath Assoc 1992; 92: 921–923.
- Burkey SH, Valentine RJ, Jackson MR, Modrall JG, Clagett GP. Acute pancreatitis after abdominal vascular surgery. J Am Coll Surg 2000; 191: 373-380.
- Halm MA. Acute gastrointestinal complications after cardiac surgery. Am J Crit Care 1996; 5: 109-118.
- Yadav D, Nair S, Norkus EP, Pitchumoni CS. Nonspesific hyperamylasemia and hyperlipasemia in diabetic ketoacidosis: incidence and correlation with biochemical abnormalities. Am J Gastroenterol 2000; 95: 3123-3128.
- Vissers RJ, Abu-laban RB, Mchugh DF. Amylase and Lipase in the emergency department: evaluation of acute pancreatitis. J Emerg Med 1999; 17: 1027-1037.

Kabul Tarihi:05.11.2007